

B Ghaye

H, 34 ans

Mélanome T2bN1a du dos opéré en 2007

Follow-up par TEP-CT annuel



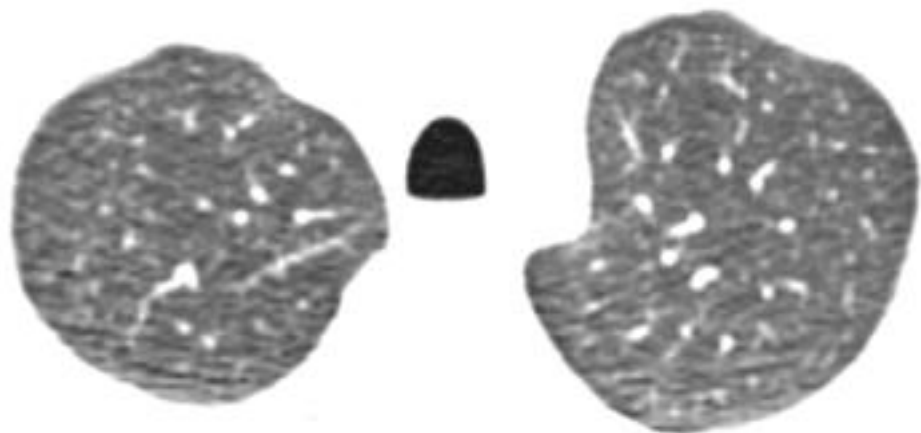

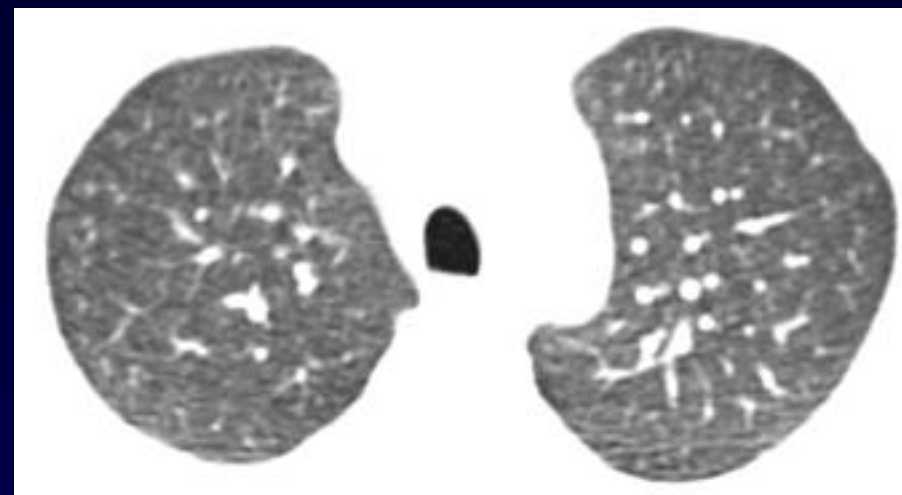

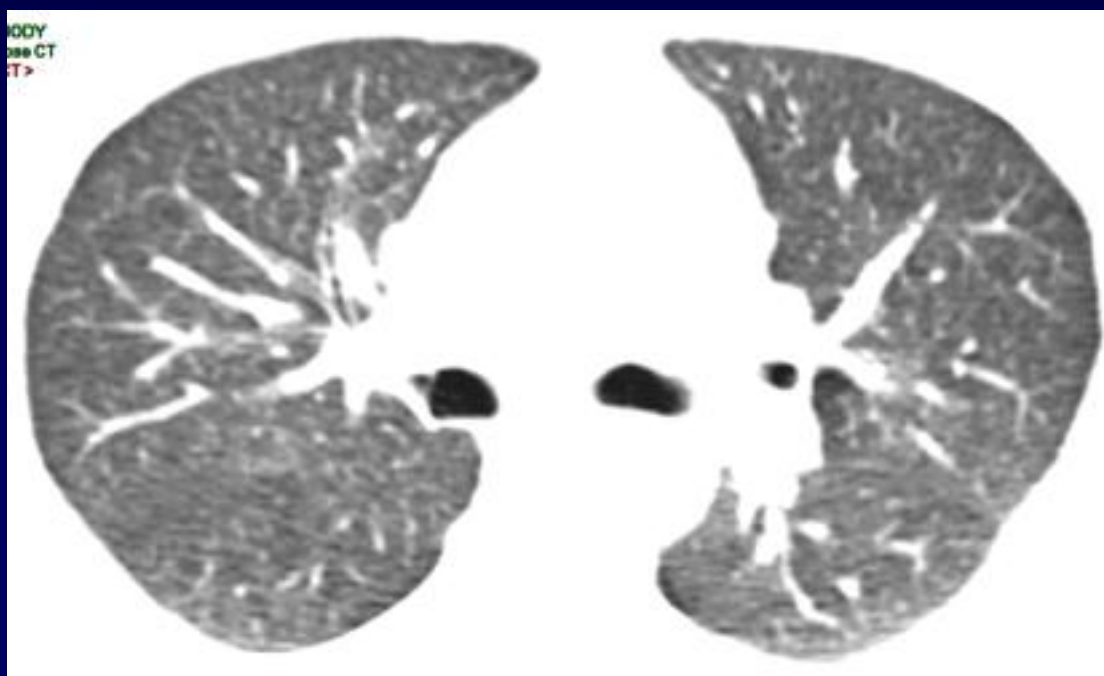

TEP-CT 6 Juin 2009



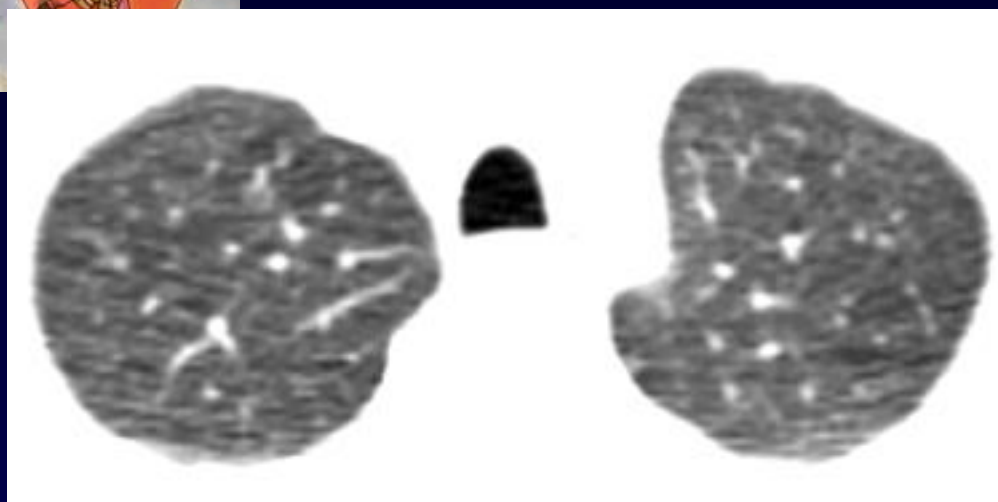

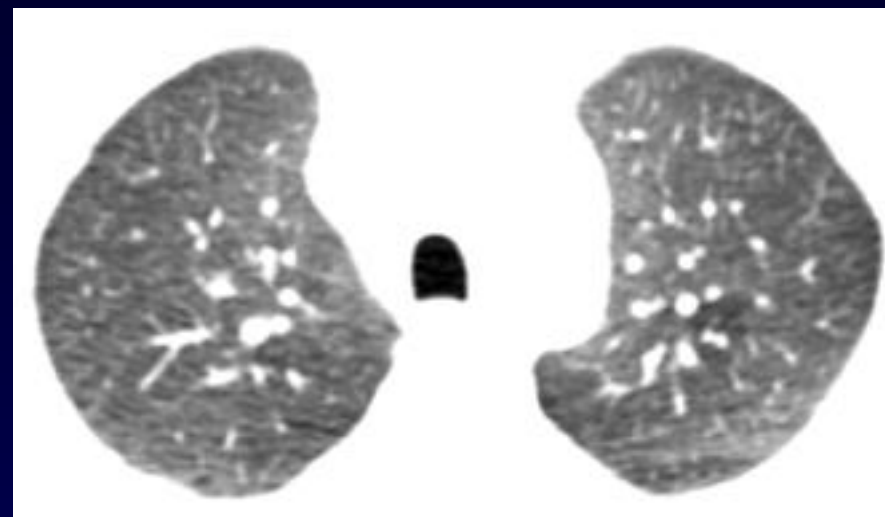

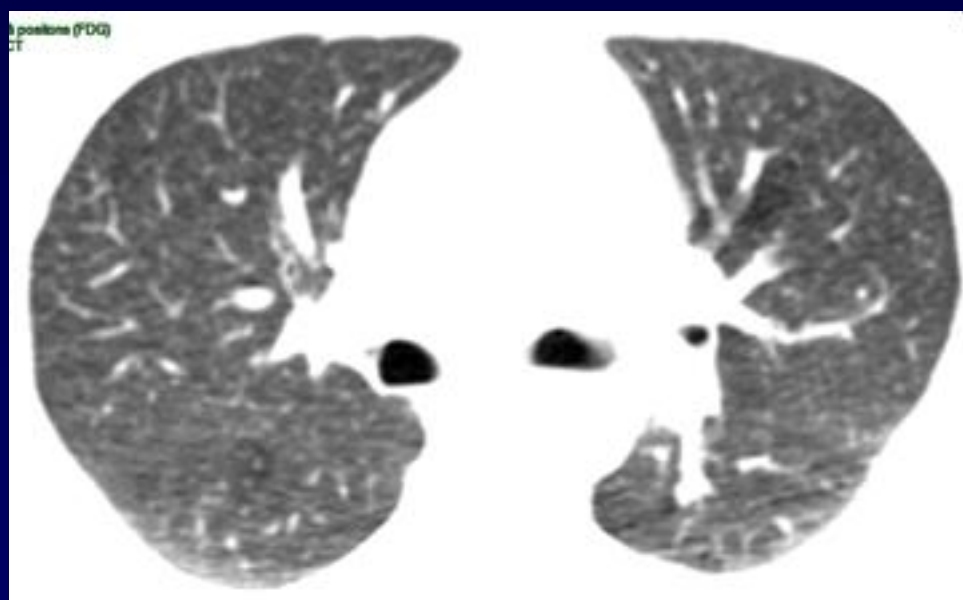

TEP-CT 7 Juillet 2010



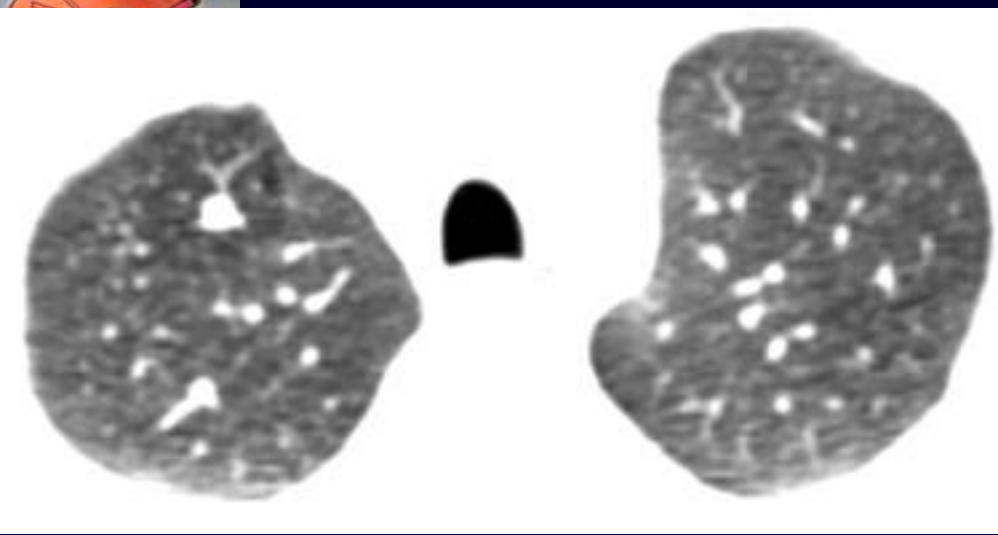

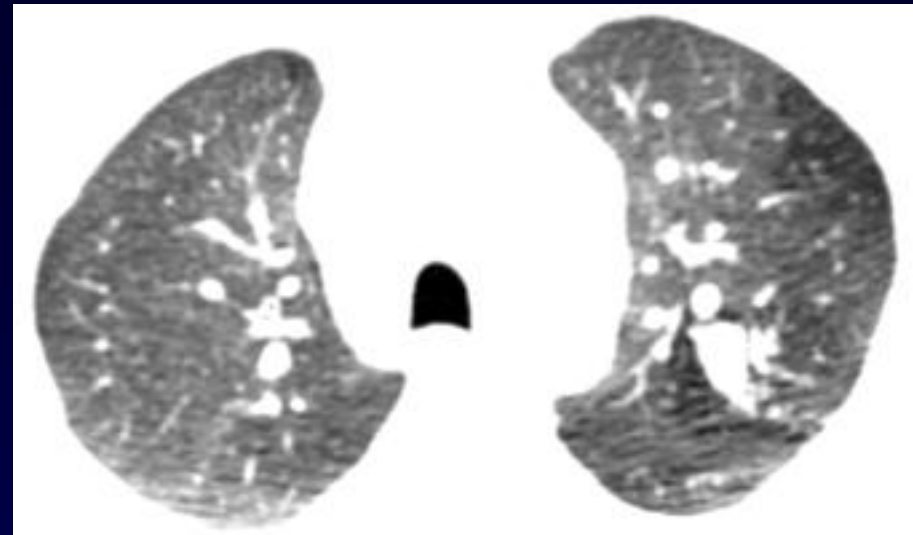

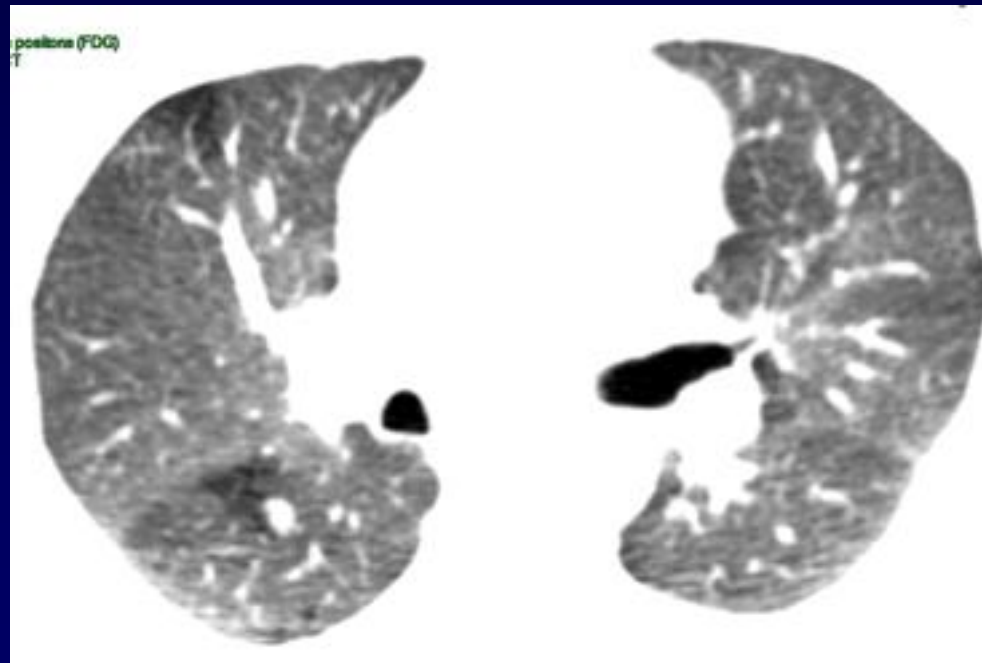

TEP-CT 16 Juillet 2012



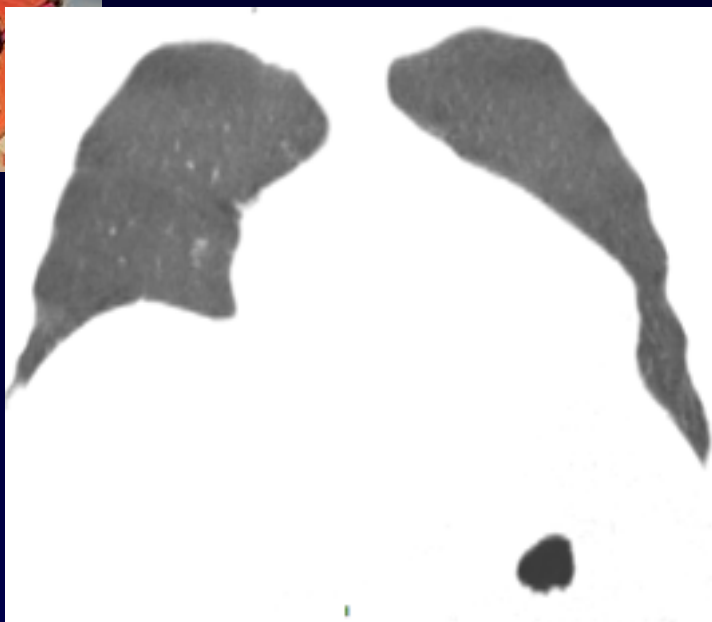

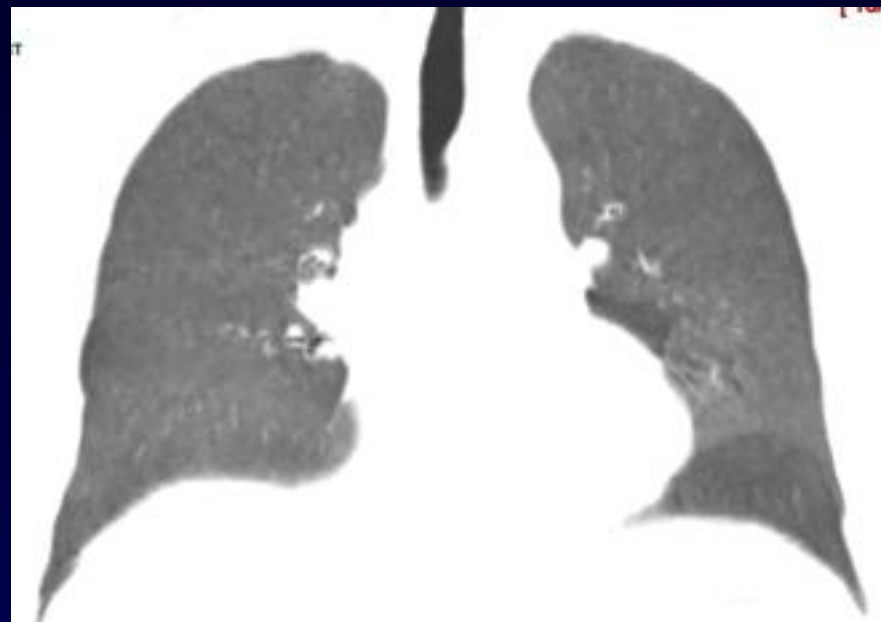

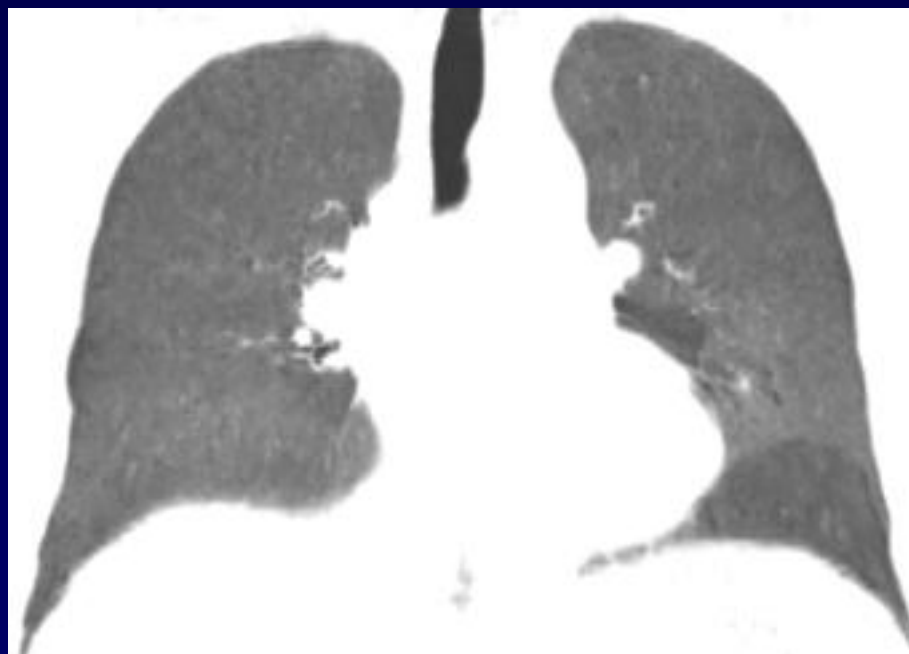

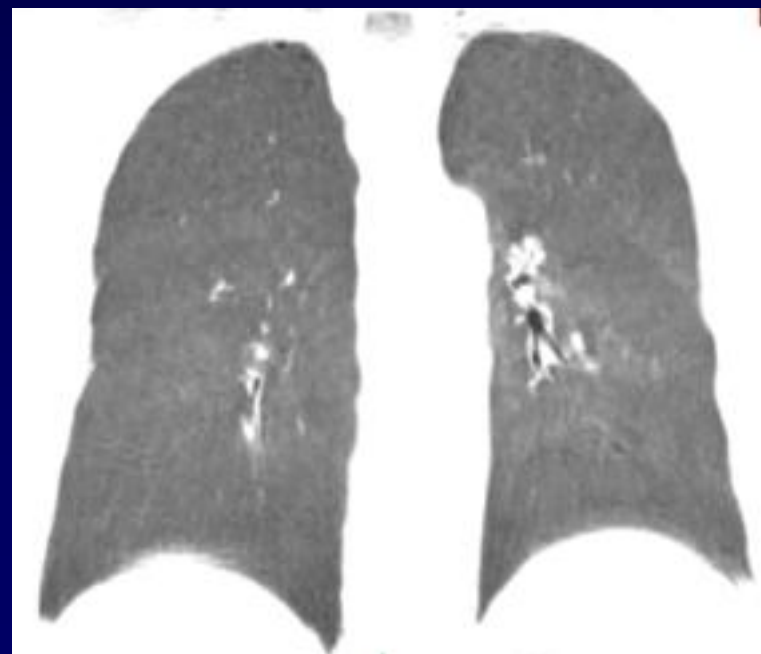

TEP-CT 6 Juin 2009



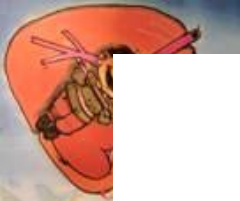

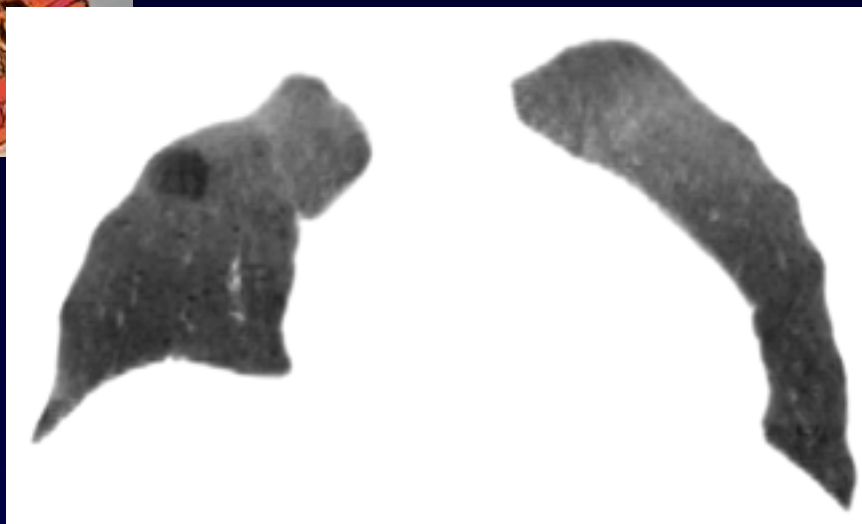

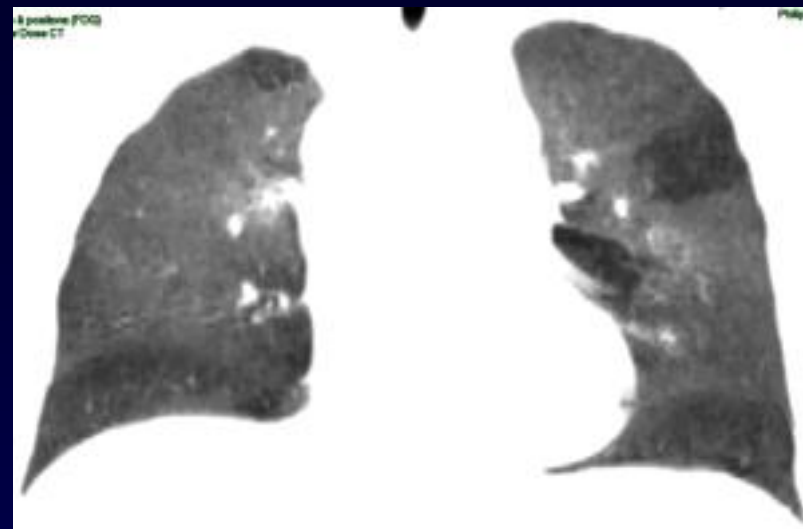

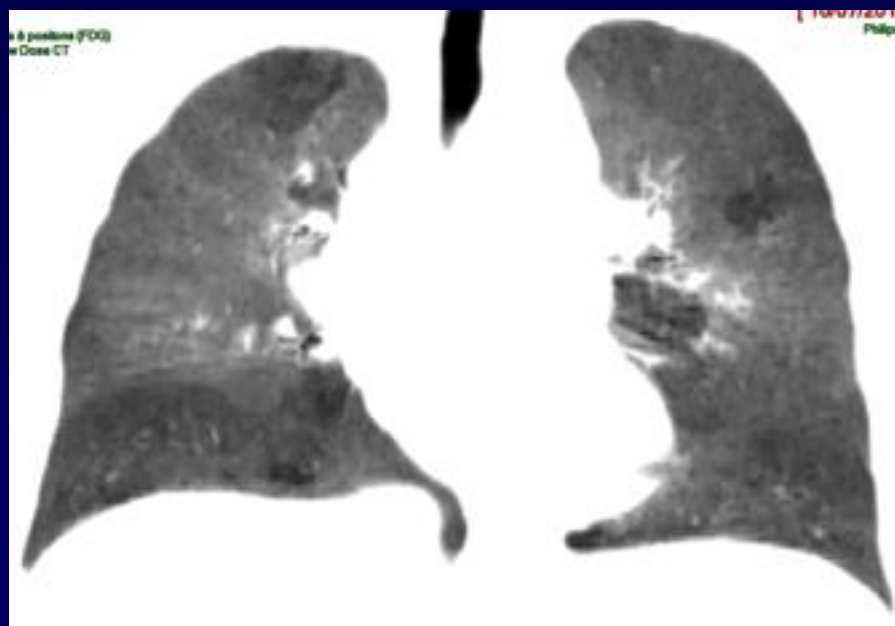

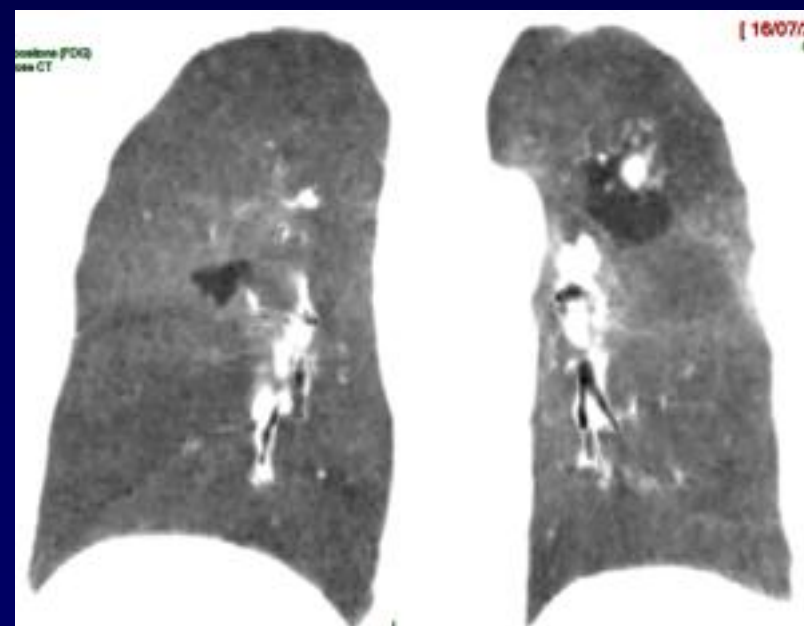

TEP-CT 16 Juillet 2012



Diagnostic ?



Diagnostic

Révélation exceptionnelle de métastases endobronchiques sous la forme d'une oligémie (vasoconstriction hypoxémique) ou d'un air trapping



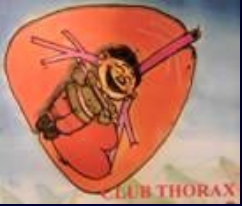

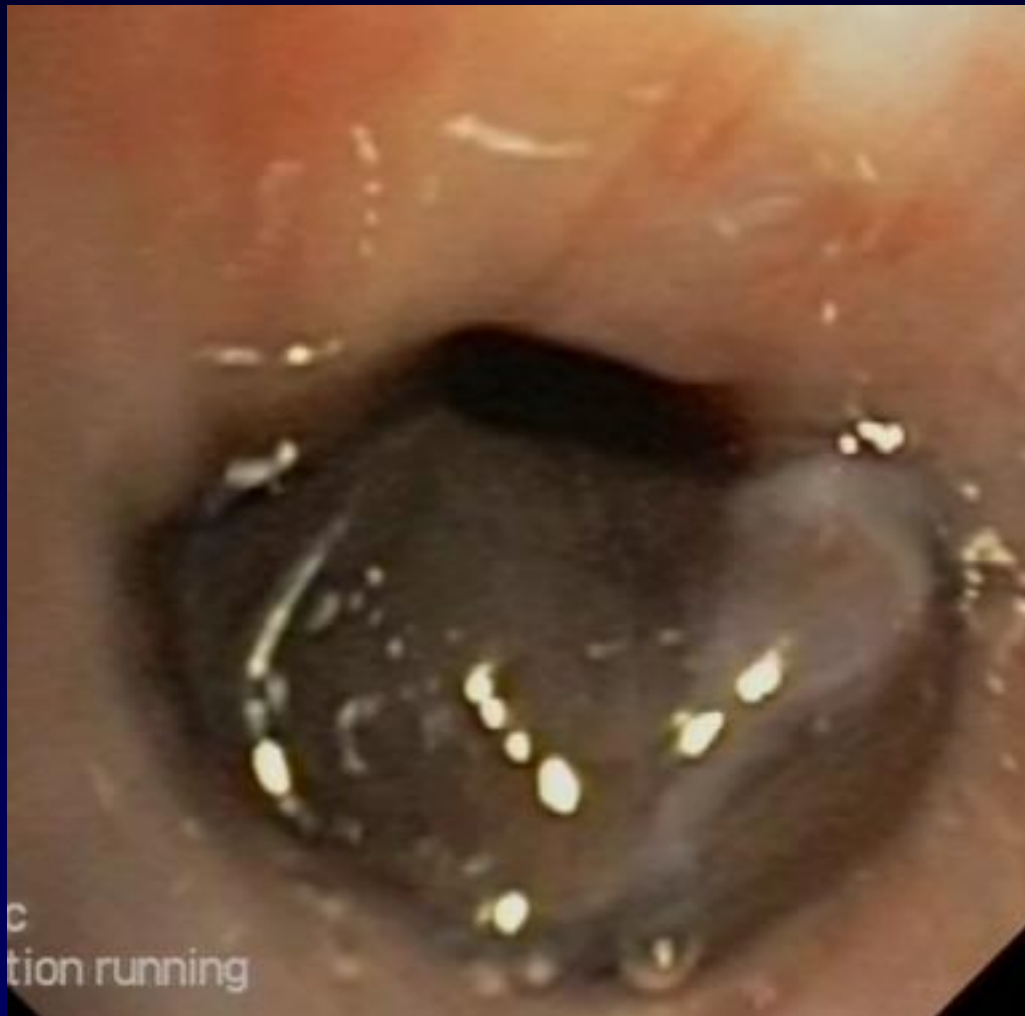

Bronche LSG:
Pathologie: métastase de mélanome